

Replacement Sheet

FIG. 2

101

electronic medical information chart system

Patients: Enter your consultation
card number Facility Staff.
Enter your name in the card no.
field and password.

card number 101a

password 101b

login 101c

Replacement Sheet

FIG. 3a

131

interview sheet

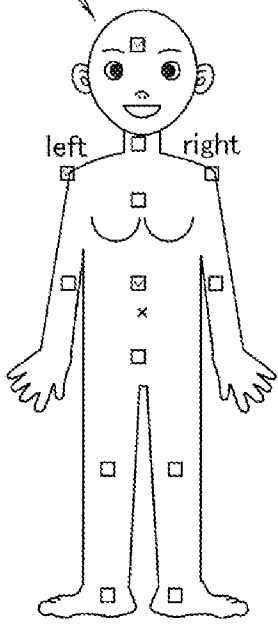
Q Do you feel pain anywhere today? 131c

Hanako Osaka 131a
date: 2003/10/03

131b

<input checked="" type="checkbox"/> face	<input type="checkbox"/> neck
<input checked="" type="checkbox"/> left shoulder	<input type="checkbox"/> right shoulder
<input type="checkbox"/> left arm	<input type="checkbox"/> right arm
<input type="checkbox"/> chest	<input checked="" type="checkbox"/> stomach
<input type="checkbox"/> waist	
<input type="checkbox"/> left leg	<input type="checkbox"/> right leg
<input type="checkbox"/> left foot	<input type="checkbox"/> right foot

to next screen
131d



Replacement Sheet

FIG. 3c

133

interview sheet

Face: How bad does it pain? Since when?

133a

Forehead degree of pain

○ ☒ ○

slightly hurts terribly hurts
hurts

133b

since when

--four or five days before this morning --

--a week to several months ago --

--six months ago --

Right temple degree of pain

○ ☒ ○

slightly hurts terribly hurts
hurts

since when

--this morning --

--a week to several months ago --

--six months to more than ten years ago --

Jaw degree of pain

○ ☒ ○

slightly hurts terribly hurts
hurts

since when

--this morning --

--a week to several months ago --

--six months to more than ten years ago --

to next screen

133c

Replacement Sheet

FIG. 4a

151a

151

150j 150i 150k 150l 150m

151f interview sheet

interview sheet(facility use)

151j Q1. Do you feel pain anywhere?

151g face

151h

• parietal region ☐ ☐ ☐ ☐

since when

• frontal region ☐ ☒ ☐ ☐

a month ago

• temporal region (right) ☐ ☐ ☐ ☐

a month ago

• temporal region (left) ☐ ☐ ☐ ☐

since when

• orbital region (right) ☐ ☐ ☐ ☐

since when

• orbital region (left) ☐ ☐ ☐ ☐

since when

• nasal region ☐ ☐ ☐ ☐

since when

• oral region ☐ ☐ ☐ ☒

others seven months

• mental region ☐ ☐ ☐ ☐

since when

neck

• anterior neck region ☐ ☐ ☐ ☐

since when

• sternocleido-mastoid region(right) ☐ ☐ ☐ ☐

since when

• sternocleido-mastoid region(left) ☐ ☐ ☐ ☐

since when

151b Hanako Osaka [chief disease name]

151c chronic sinusitis

151d diarrhea

2003.10.3

151e

Q1 Q2 Q3 Q4 Q5 Q6 Q7 Q8 Q9 Q10 Q11 Q12 Q13 Q14 Q15 Q16 Q17 Q18 Q19

shoulder

• suprascapular region (right) ☐ ☐ ☐ ☐

since when

• suprascapular region (left) ☐ ☒ ☐ ☐

a month ago

• lateral region of neck (triangle)(right) ☐ ☐ ☐ ☐

a month ago

• lateral region of neck (triangle)(left) ☐ ☐ ☐ ☐

since when

chest

• axillary region (right) ☐ ☐ ☒ ☐

four or five days

• axillary region (left) ☐ ☐ ☐ ☐

since when

• mammary region (right) ☐ ☐ ☐ ☐

since when

• mammary region (left) ☐ ☐ ☐ ☐

since when

Replacement Sheet

FIG. 4b

152

interview sheet

interview sheet(facility use)

<p>Doctor in attendance Naniwa Univ. Hospital Taro Kobe</p> <p>patient code /patient name</p> <p>Hanako Osaka [chief disease name]</p> <p>chronic sinusitis</p> <p>diarrhea</p> <p>2003.10.3</p>	<div style="border-bottom: 1px solid black; margin-bottom: 10px;"> 152a Q1. Do you feel itchy anywhere? </div> <div style="display: flex;"> <div style="flex: 1;"> <p>face</p> <ul style="list-style-type: none"> • parietal region ○ ○ ○ ○ since when • frontal region ○ ● ○ ○ a month ago • temporal region (right) ○ ○ ○ ○ since when • temporal region (left) ○ ○ ○ ○ since when • orbital region (right) ○ ○ ○ ○ since when • orbital region (left) ○ ○ ○ ○ since when • nasal region ○ ○ ○ ○ since when • oral region ○ ○ ○ ● others seven mor • mental region ○ ○ ○ ○ since when </div> <div style="flex: 1;"> <p>neck</p> <ul style="list-style-type: none"> • anterior neck region ○ ○ ○ ○ since when • sternocleidomastoid region(right) ○ ○ ○ ○ since when • sternocleidomastoid region(left) ○ ○ ○ ○ since when </div> </div> <div style="display: flex; margin-top: 20px;"> <div style="flex: 1;"> <p>shoulder</p> <ul style="list-style-type: none"> • suprascapular region (right) ○ ○ ○ ○ since when • suprascapular region (left) ○ ○ ○ ○ since when • lateral region of neck (triangle)(right) ○ ○ ○ ○ since when • lateral region of neck (triangle)(left) ○ ○ ○ ○ since when </div> <div style="flex: 1;"> <p>chest</p> <ul style="list-style-type: none"> • axillary region (right) ○ ○ ● ○ four or five days • axillary region (left) ○ ○ ○ ○ since when • mammary region (right) ○ ○ ○ ○ since when • mammary region (left) ○ ○ ○ ○ since when </div> </div>
--	--

Q1 Q2
Q3 Q4
Q5 Q6
Q7 Q8
Q9 Q10
Q11 Q12
Q13 Q14
Q15 Q16
Q17 Q18
Q19 Q18

Replacement Sheet

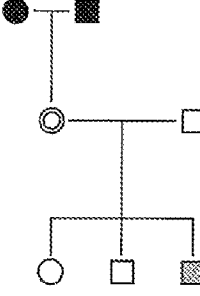
FIG. 5a

The screenshot shows a 'chart input system' window with the following components:

- 110d**: Window title bar.
- 110**: Main window area.
- 110h**: Details of chart icons.
- 111**: Main content area containing:
 - 111a**: Disease name input field (e.g., 'chronic sinusitis').
 - 111b**: Chief disease input field (e.g., 'diarrhea').
 - 111d**: Add item button.
 - 110b**: Previous/present checkboxes.
 - 110c**: Chief complaint input field (e.g., 'I have a stuffy nose').
 - 110a**: Chief complaint input field (e.g., 'I go to the lavatory five times a day').
 - 112**: Chief complaint/history of present illness section.
 - 112a**: Input field for 'clogged nose'.
 - 112b**: Input field for 'I have a stuffy nose'.
 - 112c**: Input field for 'abdominalgia'.
 - 112d**: Input field for 'I go to the lavatory five times a day'.
 - 112e**: Input field for 'Itching of foot: overall reddish and tingling'.
 - 112f**: History of present illness text area.
 - 112g**: Edit button.
 - 113**: Anamnesis section.
 - 113a**: Anamnesis input field (e.g., 'epilepsy/asthma').
 - 113b**: Anamnesis input field (e.g., 'duodenal ulcer').
 - 113c**: Add item button.
 - 113d**: Date input field (e.g., '1995/03/09').
 - 114**: Family history section.
 - 114a**: Family history input field (e.g., 'mother passed away at 79 in 2002').
 - 114b**: Family history input field (e.g., 'father stomach cancer found in 1995, 82 years old').
 - 114d**: Change to simplified version button.
- 110e**: Patient code/patient name input field (e.g., 'Hanako Osaka').
- 110f**: Chief disease name input field (e.g., 'chronic sinusitis').
- 110g**: Disease name input field (e.g., 'diarrhea').

Replacement Sheet

FIG. 5b

	2. <input type="text" value="select disease name"/> <input type="text" value="duodenal ulcer"/> <input type="text" value="2002/05/13"/>	
Doctor in attendance Naniwa Univ. Hospital Taro Kobe	<div>114b family history</div>  <div>114a</div> <ul style="list-style-type: none"> ● mother <input type="text" value="passed away at 79 in 2002"/> ■ father <input type="text" value="stomach cancer found in 1995. 82 years old."/> □ husband <input type="text" value="company employee, 42 years old."/> ○ firsts daughter <input type="text" value="company employee, 19 years old."/> □ first son <input type="text" value="17 years old."/> ■ second son <input type="text" value="aspirin asthma 14 years old."/> <div>114d change to simplified version</div>	
patient code /patient name		
Hanako Osaka [chief disease name]		
chronic sinusitis		
diarrhea		
disease name	<div>115 observations</div> <div>115a</div>  <div>2003.09.10</div> <div>edit</div>	
chief complaint / history of present illness	<div>115b inspection</div> <div>115c</div> <div>2003.09.10</div> <div>edit</div>	
anamnesis	<div>115d add item</div> <div>2003.09.10</div> <div>edit</div>	
anamnesis of family members	<div>add item</div> <div>search image inspection</div> <div>search general inspection</div>	
observations		
inspection		
treatment		
next- reservation		
dosage		
injection		
comments		

Replacement Sheet

FIG. 5c

	duodenal ulcer		2002/05/13	
Doctor in attendance Naniwa Univ. Hospital Taro Kobe	<div>116 inspection</div> <div>116a</div> <div>116d add item</div> <div>116b</div> <div> <input type="checkbox"/> search image inspection <input type="checkbox"/> search general inspection </div> <div> inspection name: <input type="text"/> inspection ID: <input type="text"/> date: <input type="text"/> type of icon: <input type="text"/> </div> <div> inspection name: <input type="text"/> inspection ID: <input type="text"/> date: <input type="text"/> type of icon: <input type="text"/> </div> <div> <input type="button" value="search"/> <input type="button" value="search"/> </div>			
patient code /patient name				
Hanako Osaka [chief disease name]				
chronic sinusitis	<div>117 treatment</div> <div>117a</div> <div>117b</div> <div>117c</div> <div>117d add item</div> <div> 1. select treatment name: nose treatment inspection required at next visit </div> <div> 2. select treatment name: nose nebulizer (vestron) </div>			
diarrhea				
disease name				
chief complaint / history of present illness	<div>118 dosage</div> <div>118a</div> <div>118b</div> <div>118c</div> <div>118d</div> <div>118f add item</div> <div>118e</div> <div> 1. select treatment name: Flomox 3T 3 times 3 days </div> <div> 2. select treatment name: Transamin 3c 3 times 2 days </div> <div> 3. select treatment name: Miya-BM 3g 3 times 3 days </div>			
anamnesis				
anamnesis of family members				
observations				
inspection				
treatment	<div>119 injection/instillation</div> <div>119a</div> <div>119b</div> <div>119c</div> <div>119e add item</div> <div> 1. select treatment name: Isebacin 200mg intravenous injection </div> <div> 2. select treatment name: Physiological saline 100cc </div> <div>119d</div> <div> <input type="checkbox"/> instillation </div>			
next- reservation				
dosage				
injection				
comments				

Replacement Sheet

FIG. 5d

Hanako Osaka [chief disease name] chronic sinusitis diarrhea disease name chief complaint / history of present illness anamnesis anamnesis of family members observations inspection treatment next- reservation dosage injection comments	injection/instillation
	<div>add item</div> <div>1. select treatment name | Isebacin | 200mg | intravenous injection | +</div><div>2. select treatment name | Physiological saline | 100cc</div>
	<div><input type="checkbox"/> instillation 119f</div> <div>dilution: dilution solution Solita T-3 | 500cc</div> <div>content: 1. Broact | 2g</div> <div>2. Solu-Cortef | 200mg</div> <div>3. Ropion | 5mg</div> <div>4. Transamin-S | 20cc</div>
	<div>119g</div> <div>120</div> <div>next reservation</div> <div>03.10.12 13:00~</div> <div>121</div> <div>comments</div> <div>121b</div> <div><div></div><div>handwriting</div><div>edit 121a</div></div>

Replacement Sheet

FIG. 12b

